E WJ

Submit a Manuscript: https://www.f6publishing.com

World J Gastrointest Endosc 2023 July 16; 15(7): 496-509

DOI: 10.4253/wjge.v15.i7.496

ISSN 1948-5190 (online)

MINIREVIEWS

Review of oral and pharyngolaryngeal benign lesions detected during esophagogastroduodenoscopy

Masaya Iwamuro, Kenta Hamada, Seiji Kawano, Yoshiro Kawahara, Motoyuki Otsuka

Specialty type: Gastroenterology and hepatology

Provenance and peer review: Invited article; Externally peer reviewed.

Peer-review model: Single blind

Peer-review report's scientific quality classification

Grade A (Excellent): 0 Grade B (Very good): 0 Grade C (Good): C Grade D (Fair): D, D Grade E (Poor): E

P-Reviewer: Rathi PM, India; Vissink A, Netherlands; Yu H, China; Zharikov YO, Russia

Received: February 27, 2023 Peer-review started: February 27, 2023 First decision: May 16, 2023 Revised: May 30, 2023 Accepted: June 14, 2023 Article in press: June 14, 2023 Published online: July 16, 2023



Masaya lwamuro, Kenta Hamada, Seiji Kawano, Motoyuki Otsuka, Department of Gastroenterology and Hepatology, Okayama University Graduate School of Medicine, Dentistry, and Pharmaceutical Sciences, Okayama 700-8558, Japan

World Journal of *Gastrointestinal*

Endoscopy

Yoshiro Kawahara, Department of Practical Gastrointestinal Endoscopy, Okayama University Graduate School of Medicine, Dentistry, and Pharmaceutical Sciences, Okayama 700-8558, Japan

Corresponding author: Masaya Iwamuro, MD, PhD, Assistant Professor, Doctor, Department of Gastroenterology and Hepatology, Okayama University Graduate School of Medicine, Dentistry, and Pharmaceutical Sciences, 2-5-1 Shikata-cho, Kita-Ku, Okayama 700-8558, Japan. pr145h2k@okayama-u.ac.jp

Abstract

Recent advancements in endoscopy equipment have facilitated endoscopists' detection of neoplasms in the oral cavity and pharyngolaryngeal regions. In particular, image-enhanced endoscopy using narrow band imaging or blue laser imaging play an integral role in the endoscopic diagnosis of oral and pharyngolaryngeal cancers. Despite these advancements, limited studies have focused on benign lesions that can be observed during esophagogastroduodenoscopy in the oral and pharyngolaryngeal regions. Therefore, this mini-review aimed to provide essential information on such benign lesions, along with representative endoscopic images of dental caries, cleft palate, palatal torus, bifid uvula, compression by cervical osteophytes, tonsil hyperplasia, black hairy tongue, oral candidiasis, oral and pharyngolaryngeal ulcers, pharyngeal melanosis, oral tattoos associated with dental alloys, retention cysts, papilloma, radiation-induced changes, skin flaps, vocal cord paresis, and vocal fold leukoplakia. Whilst it is imperative to seek consultation from otolaryngologists or dentists in instances where the diagnosis cannot be definitively ascertained by endoscopists, the merits of attaining foundational expertise pertaining to oral and pharyngolaryngeal lesions are unequivocal. This article will be a valuable resource for endoscopists seeking to enhance their understanding of oral and pharyngolaryngeal lesions.

Key Words: Benign diseases; Diagnosis; Esophagogastroduodenoscopy; Non-neoplastic lesions; Oral lesions; Pharyngolaryngeal lesions

©The Author(s) 2023. Published by Baishideng Publishing Group Inc. All rights reserved.



Core Tip: During esophagogastroduodenoscopy, various lesions other than squamous cell carcinoma can be detected in the oral cavity and pharyngolaryngeal regions. These include dental caries, cleft palate, palatal torus, bifid uvula, compression by cervical osteophytes, tonsil hyperplasia, black hairy tongue, oral candidiasis, oral and pharyngolaryngeal ulcers, pharyngeal melanosis, oral tattoos associated with dental alloys, retention cysts, papilloma, radiation-induced changes, skin flaps, vocal cord paresis, and vocal fold leukoplakia. Endoscopists must possess adequate knowledge about these lesions and promptly identify and diagnose them during an endoscopic examination.

Citation: Iwamuro M, Hamada K, Kawano S, Kawahara Y, Otsuka M. Review of oral and pharyngolaryngeal benign lesions detected during esophagogastroduodenoscopy. World J Gastrointest Endosc 2023; 15(7): 496-509 URL: https://www.wjgnet.com/1948-5190/full/v15/i7/496.htm DOI: https://dx.doi.org/10.4253/wjge.v15.i7.496

INTRODUCTION

Recent advances in endoscopy equipment have enabled endoscopists to detect neoplasms in the oral cavity and pharyngolaryngeal region. In particular, image-enhanced endoscopy using narrow band imaging (NBI) or blue laser imaging (BLI) play an integral role in the endoscopic diagnosis of oral and pharyngolaryngeal cancers [1-4]. For instance, early-stage squamous cell carcinoma in the oral and pharyngolaryngeal regions typically exhibits a well-demarcated brownish area with irregular microvasculature on NBI or BLI, which resembles the features of early-stage esophageal cancer. A prospective, controlled cohort study on structured screening of the oropharynx, hypopharynx, and larynx using esophagogastroduodenoscopy revealed significantly increased detection rates of precancerous and early cancerous lesions compared with those without structured examination of the pharyngolaryngeal area [5]. A retrospective observational study revealed that the prevalence of pharyngeal cancer, which was detected during esophagogastroduodenoscopy using NBI, was 0.26% (29/11050)[6]. These results reinforce the growing importance of screening examinations of the laryngopharyngeal area. However, despite the increasing number of articles on the endoscopic features and treatment of squamous cell carcinoma, few articles have focused on benign lesions occurring in the oral and pharyngolaryngeal regions. Herein, we present the endoscopic images of 17 types of lesions detected in the oral and pharyngolaryngeal areas, and review articles associated with these lesions.

DENTAL CARIES

Dental caries, also known as dental cavities or tooth decay, are areas of the teeth that have been damaged and weakened by acid-producing bacteria. This damage results in a hole or pit in the tooth, which can cause pain, sensitivity, and other oral health problems^[7]. Progressive damage results in significant destruction of the teeth. If the infection is left untreated or becomes severe, the bacteria causing dental caries spread to other parts of the body via the bloodstream, i.e., sepsis, which is a life-threatening condition. Thus, it is important to diagnose dental caries promptly, and maintain good oral hygiene from the standpoint of internists. Furthermore, diabetes is significantly correlates with dental caries[8]. High blood glucose levels make the teeth and gums more susceptible to decay and periodontal diseases. Additionally, patients with diabetes may produce less saliva, leading to dry mouth, another factor that contributes to tooth decay. While visual dental examinations by dental professionals such as hygienists and dentists are crucial, esophagogastroduodenoscopy screening of teeth may be advantageous, particularly in individuals with diabetes. Unfavorable dental health and untreated cavities also lead to periodontal diseases, which are reportedly associated with an increased risk of certain digestive conditions, such as gastroesophageal reflux disease and peptic ulcers[9,10].

Dental caries are visible as discolored or darkened spots, rough or uneven surfaces, visible cavities or holes, or even grossly destroyed areas on teeth. Figure 1 shows representative images of grossly decayed teeth. A 28-year-old man (Case 1) underwent craniotomy for craniopharyngioma, and was treated for panhypopituitarism, diabetes insipidus, and diabetes mellitus. The intraoral view revealed multiple residual roots with carious lesions (Figure 1A). In another 69-yearold man with diabetes mellitus (Case 2), esophagogastroduodenoscopy revealed a severely damaged tooth (Figure 1B).

CLEFT PALATE

Cleft palate is a congenital anomaly characterized by a split or opening in the palate, which serves as a demarcation between the oral and nasal cavities. This condition arises from inadequate fusion of the tissues that form the palate during fetal development, and may manifest in varying degrees of severity, size, and location, affecting the soft palate (posterior part of the mouth), hard palate (anterior part of the mouth), or both[11-13]. In severe cases, fissures may extend into the nasal cavity. The global incidence of cleft lip and/or palate is approximately 1 in 700 live births, signifying its substantial occurrence as a congenital anomaly^[14]. Surgical intervention is the primary treatment modality for cleft palate, although additional therapeutic measures, such as speech therapy and dental management, may be warranted.



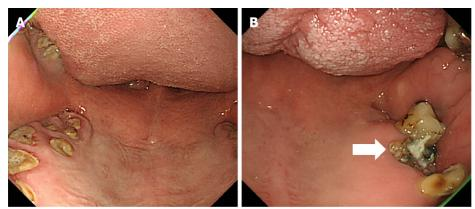

DOI: 10.4253/wjge.v15.i7.496 Copyright ©The Author(s) 2023

Figure 1 Endoscopic images of dental caries. A: Case 1. A 28-year-old man with panhypopituitarism, diabetes insipidus, and diabetes mellitus had multiple residual roots and carious lesions; B: Case 2. A 69-year-old man with diabetes mellitus also had a severely damaged tooth (arrow).

A hole on the palate was observed in a 67-year-old man (Case 3) during esophagogastroduodenoscopy (Figure 2). The patient had been previously diagnosed with cleft palate and mild dysarthria.

PALATAL TORUS

Palatal torus, or torus palatinus, is a bony lump that develops in the hard palate. Protrusions are benign, non-neoplastic lesions caused by overgrowth of osseous tissue [15-17]. The palatal torus is typically round or lobed and varies in size. Treatment is not required because it is generally asymptomatic.

A 62-year-old man with maxillary cancer (Case 4) underwent esophagogastroduodenoscopy for cancer screening. A protruding lesion was identified in the roof of the mouth (Figure 3A and B). Computed tomography (CT) images showed a bony structure in the hard palate (Figure 3C), confirming the diagnosis of palatal torus. In this patient, although the CT scan was performed for maxillary cancer, the diagnosis of palatal torus was easily and definitively established through palpation of the protrusion with the index finger, thereby confirming its bony solidity.

BIFID UVULA

Bifid uvula is a congenital anomaly in which the uvula is split into two lobes or appears notched [18,19]. The bifurcation of the uvula is considered a minor variation in the normal anatomy, and is usually not associated with any health problems. The prevalence of bifid uvula is estimated to be 0.4%-3.3% among the general population[20].

A uvula with a bisecting tip was unexpectedly identified in a 75-year-old woman (Case 5) (Figure 4). As the patient did not present with either cleft palate or any discernible subjective symptoms, no intervention was deemed necessary for the bifid uvula.

COMPRESSION BY CERVICAL OSTEOPHYTE

Compression by cervical osteophytes, which are bony outgrowths on the cervical vertebrae, can cause deformities in the oropharynx, hypopharynx, and larynx due to their proximity and pressure on these structures. As osteophytes grow and compress, they can lead to narrowing or obstruction of adjacent tissues[21-23]. The presence of a deformity in the pharyngolaryngeal region, specifically in proximity to the pyriform sinus, may pose a challenge during endoscope insertion. The diagnosis of cervical osteophytes is made based on CT imaging. Previous reports have suggested that a similar deformity may manifest with medialization of the common carotid artery^[5].

Esophagogastroduodenoscopy revealed a submucosal bulge on the dorsal side of the oropharynx in an 87-year-old man (Case 6) (Figure 5A). CT images showed a bone protrusion on the anterior side of the cervical vertebra (Figure 5B). Another patient (69-year-old man, Case 7) exhibited deformation of the right dorsal side of the hypopharynx (Figure 5C). CT images revealed bone outgrowth on the right anterior side of the cervical vertebra (Figure 5D).

TONSIL HYPERTROPHY

Tonsil hypertrophy can be caused by diverse etiological factors such as recurrent infections, allergies, and genetic factors.



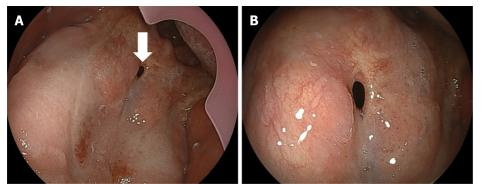

DOI: 10.4253/wjge.v15.i7.496 Copyright ©The Author(s) 2023.

Figure 2 Endoscopic images of cleft palate. A and B: Case 3. A 67-year-old man had a hole in the palate (arrow). The patient was previously diagnosed with cleft palate and mild dysarthria.

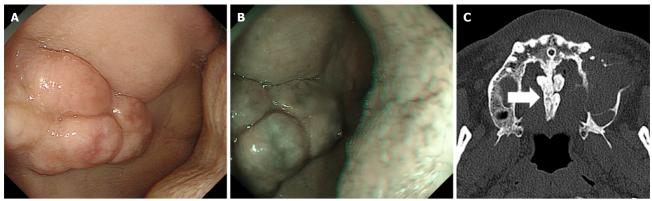

DOI: 10.4253/wjge.v15.i7.496 Copyright ©The Author(s) 2023.

Figure 3 Endoscopic and computed tomography images of palatal torus. A–C: Case 4. A protruding lesion was identified in the roof of the mouth of a 62-year-old man; A: White light; B: Narrow band imaging; C: Computed tomography image showing a bony structure in the hard palate (arrow).

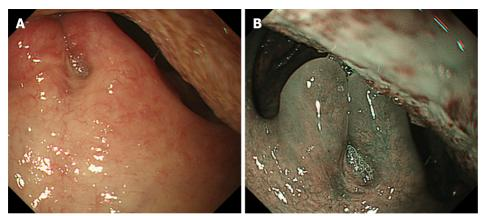

DOI: 10.4253/wjge.v15.i7.496 Copyright ©The Author(s) 2023.

Figure 4 Endoscopic images of bifid uvula. A and B: Case 5. A 75-year-old woman had a uvula with a bisecting tip; A: White light; B: Narrow band imaging.

Tonsil hypertrophy can lead to several related issues depending on the severity and extent of enlargement[24]. The associated symptoms include difficulty in swallowing, breathing difficulties such as snoring or sleep apnea[25], chronic infections, speech problems, and changes in facial structure called "adenoid face". Evaluation of the tonsils is generally important before endoscopic examination using sedatives because significant tonsil hypertrophy potentially causes breathing difficulties. If a patient has enlarged tonsils, a healthcare provider may choose to take additional precautions, such as adjusting the dosage of sedative medication, or monitoring the patient's breathing more closely during the sedation procedure. In addition, hypertrophic tonsils prevent endotracheal intubation[26].

Bishideng® WJGE | https://www.wjgnet.com

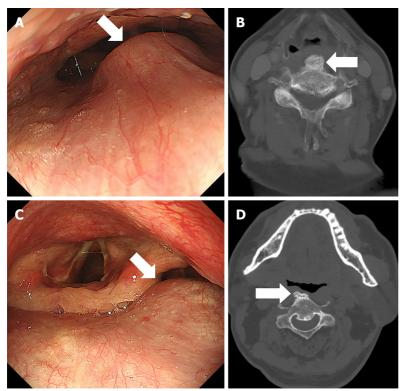

DOI: 10.4253/wjge.v15.i7.496 Copyright ©The Author(s) 2023.

Figure 5 Endoscopic and computed tomography images of compression by cervical osteophyte. A: Case 6. An 87-year-old man had a submucosal bulge on the dorsal side of the oropharynx (arrow); B: Case 6. Computed tomography (CT) imaging showed a bone protrusion on the anterior side of the cervical vertebra (arrow); C: Case 7. Deformation was observed on the right dorsal side of the hypopharynx in a 69-year-old man (arrow); D: Case 7. CT image showing outgrowth of the bone of the cervical vertebra (arrow).

A 23-year-old woman (Case 8) underwent screening via esophagogastroduodenoscopy, and hypertrophic tonsils were unexpectedly identified (Figure 6). The patient was asymptomatic, therefore no therapeutic intervention was required for the tonsil hypertrophy.

BLACK HAIRY TONGUE

Black hairy tongue manifests as a superficial, dark, and furry carpet-like growth on the tongue. The precise etiology of this lesion remains uncertain, although it is deemed to be a transient and benign condition that is linked to inadequate oral hygiene, tobacco use, and specific medications such as antibiotics[27-29]. Medical intervention is typically not necessary for black hairy tongue, despite its unattractive appearance. It can be resolved by maintaining better oral hygiene and eliminating causative agents, such as abstaining from smoking and refraining from the use of specific medications.

A 65-year-old man (Case 9) diagnosed with schizophrenia and advanced colon cancer, who had become incapacitated due to mental impairments, was admitted to our hospital. Esophagogastroduodenoscopy revealed a black hairy tongue (Figure 7A). A black hairy tongue was also observed in an 86-year-old woman (Case 10) diagnosed with polymyalgia rheumatica after administration of steroids (10 mg prednisolone) (Figure 7B).

ORAL CANDIDIASIS

Candida sp. are commensal fungi that reside in the oral mucosa. However, in individuals with compromised immune systems, they can become pathogenic and instigate opportunistic infections. Oral candidiasis can be caused by different species of Candida, among which Candida albicans is the most common pathogen. Other species that can cause oral candidiasis include C. glabrata, C. tropicalis, C. parapsilosis, and C. krusei. Oral candidiasis, also known as oral thrush, is characterized by white or creamy plaques within the mouth [30-32]. Antifungal medication and proper oral hygiene practices are effective for the treatment of oral candidiasis.

Physical examination revealed white adhesions in the mouth of a 63-year-old woman with hypertension and chronic thyroiditis (Case 11). Esophagogastroduodenoscopy revealed multiple white plaques in the oral cavity, pharynx, larynx, and esophagus (Figure 8). A biopsy of the white lesions showed fungi, confirming the diagnosis of oral, pharyngolaryngeal, and esophageal candidiasis.



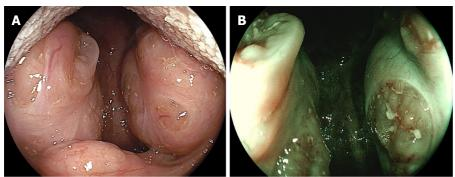

DOI: 10.4253/wjge.v15.i7.496 Copyright ©The Author(s) 2023.

Figure 6 Endoscopic images of tonsil hyperplasia. A and B: Case 8. Hypertrophic tonsils were unexpectedly identified in a 23-year-old woman who underwent screening esophagogastroduodenoscopy; A: White light; B: Blue laser imaging.

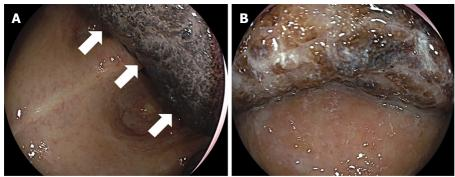

DOI: 10.4253/wjge.v15.i7.496 Copyright ©The Author(s) 2023.

Figure 7 Endoscopic images of black hairy tongue. A: Case 9. A 65-year-old man with schizophrenia and advanced colon cancer presented with black hairy tongue (arrows); B: Case 10. A black hairy tongue was observed in an 86-year-old woman with polymyalgia rheumatica.

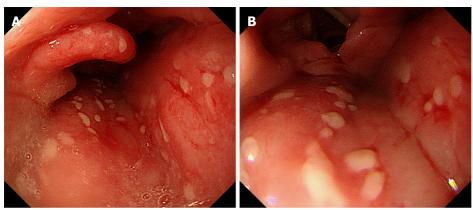

DOI: 10.4253/wjge.v15.i7.496 Copyright ©The Author(s) 2023.

Figure 8 Endoscopic images of oral candidiasis. A and B: Case 11. A 63-year-old woman had multiple white plaques in the oral cavity, pharynx, larynx, and esophagus. Endoscopic biopsy revealed fungal infection, confirming the diagnosis of candidiasis.

CORROSIVE INJURY

Corrosive injury in the oral and pharyngolaryngeal regions occurs following exposure to corrosive agents, including acids, alkalis (bases), or other potent chemicals[33]. The ingestion of corrosive substances primarily occurs as acts of deliberate self-harm in adults and accidentally in children. Corrosive substances can induce profound harm upon contact with the mouth, throat, and larynx. According to a study investigating individuals who ingested ammonia, 69.8% of patients (30 out of 43) displayed oropharyngeal lesions[34]. The severity of the injury is contingent upon multiple factors, including the concentration, volume, and duration of exposure to the corrosive substance, as well as the nature of the chemical involved. Reports indicate that early endoscopy within 12-24 h after ingestion enables careful assessment of anatomical disruptions in the oropharyngolaryngeal areas[35] and the esophagus, stomach, and duodenum.



ORAL AND PHARYNGOLARYNGEAL ULCERS

The manifestation of oral and pharyngolaryngeal ulcers stems from their diverse etiologies. Differential diagnosis depends on the patient's history, physical examination findings, and any accompanying symptoms. Common differential diagnoses include bacterial (e.g., Streptococcus sp.) and viral infections (e.g., herpes simplex virus, Epstein-Barr virus, cytomegalovirus, and Coxsackie virus), autoimmune disorders (e.g., Behcet's disease, systemic lupus erythematosus, and Crohn's disease), skin diseases (e.g., pemphigus vulgaris and mucous membrane pemphigoid), trauma (e.g., biting and scratching), allergic reactions, chemical irritation, and neoplasms[36,37]. Thus, physicians must uncover the underlying cause of the disease in patients with chronic relapsing or intractable ulcers in the oral and pharyngolaryngeal regions.

A 64-year-old woman (Case 12) was referred to our hospital for evaluation of oral ulceration and fever. During her hospitalization, the patient developed macrocytic anemia and neutropenia. Subsequent bone marrow examination led to a diagnosis of myelodysplastic syndrome with trisomy 8. Colonoscopy revealed multiple ulcers involving Bauhin's valve, and esophagogastroduodenoscopy revealed ulcers in the oral cavity (Figure 9). Behçet's disease-like symptoms have been reported to arise in conjunction with myelodysplastic syndrome involving trisomy 8[38].

MELANOSIS

Melanosis is characterized by the presence of dark pigmentation in the epithelium. Melanosis in the oral and pharyngolaryngeal regions is also known as smoker's melanosis, as it typically manifests in up to 30% of chronic smokers and gradually regresses following smoking cessation[39]. One study demonstrated a robust correlation between the presence of melanosis and elevated susceptibility to squamous cell carcinoma in the oral cavity, pharynx, larynx, or esophagus[40]. These results suggest that screening for squamous cell carcinoma is important in patients with melanosis.

In a 58-year-old man (Case 13) with advanced esophageal cancer (Figure 10A), melanosis was identified in the pharynx (Figure 10B). The patient had a history of smoking 20 cigarettes daily for 39 years.

ORAL TATTOOS ASSOCIATED WITH DENTAL ALLOYS

Oral tattoos, also known as amalgam tattoos or intraoral tattoos, are characterized by pigmentation or staining of oral tissues, most commonly affecting the gingiva and mucosa of the oral cavity[41-43]. Discoloration arises from exposure to dental restorative materials containing metals including amalgam, gold, and various alloys. Although oral tattoos are generally considered benign and do not cause any symptoms, they can be a source of cosmetic concerns. Additionally, in some instances, they can be misdiagnosed as oral melanoma or other pigmented lesions, warranting an appropriate diagnosis and follow-up by a dental professional or otolaryngologist.

Multiple points of black pigmentation were identified bilaterally on the buccal mucosa of a 68-year-old man (Case 14) (Figure 11)[42]. We performed an endoscopic biopsy of the lesion to exclude melanoma, which revealed no neoplastic cells. Since the pigmented lesions were adjacent to the metal crowns of gold-silver-palladium alloys, we diagnosed oral tattoos associated with dental restorative materials.

RETENTION CYSTS

Retention cysts are the most prevalent benign lesions of the pharyngeal and laryngeal mucosa. These cysts are lined with epithelial tissue and are characterized by the presence of serous or mucous fluid[44,45]. The pathogenesis of these cysts is believed to involve dilation and obstruction of the mucous gland ducts within the lamina propria or deeper layers of the pharyngolaryngeal region due to the retention of secretions and/or chronic inflammatory processes. Most small and asymptomatic cysts do not require treatment. However, larger cysts or those causing significant symptoms, such as dysphagia, dysphonia, or respiratory distress, may require intervention.

Figure 12A and B show a retention cyst incidentally observed on the ventral side of the epiglottis in a 60-year-old man (Case 15) during esophagogastroduodenoscopy (Figure 12A and B). In an 80-year-old woman (Case 16), a retention cyst was identified on the left side of the epiglottis (Figure 12C). Neither of the patients exhibited any symptoms associated with the presence of epiglottic cysts.

PAPILLOMA

Papillomas in the oral and pharyngolaryngeal regions are benign tumors that generally present exophytic growth with wart-like projections[46,47]. The microscopic features of pharyngeal papillomas typically include papillary architecture, hyperkeratosis, koilocytosis, and fibrovascular cores. Considering the benign nature of papillomas, treatment is reserved only for symptomatic cases.

Reddish wart-like projections were observed on the uvula of a 67-year-old man (Case 17) during esophagogastroduodenoscopy (Figure 13A). Magnifying NBI revealed dilated microvasculature, arranged in an orderly manner, and



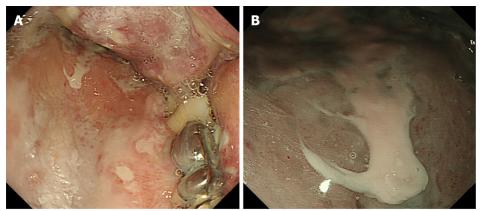

DOI: 10.4253/wjge.v15.i7.496 Copyright ©The Author(s) 2023.

Figure 9 Endoscopic images of oral and pharyngolaryngeal ulcers. A and B: Case 12. A 64-year-old female patient was diagnosed with myelodysplastic syndrome with trisomy 8. The patient had multiple ulcers in the oral cavity. A: White light; B: Narrow band imaging.

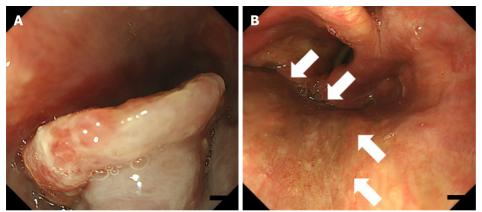

DOI: 10.4253/wjge.v15.i7.496 Copyright ©The Author(s) 2023.

Figure 10 Endoscopic images of pharyngeal melanosis. A: Case 13. A 58-year-old man presented with advanced esophageal cancer; B: Case 13. The patient had melanosis in the pharynx (arrows).

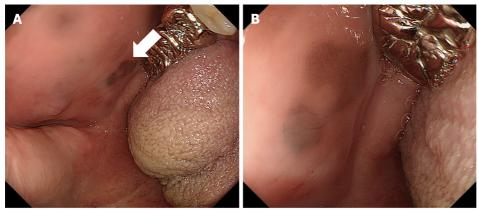

DOI: 10.4253/wjge.v15.i7.496 Copyright ©The Author(s) 2023.

Figure 11 Endoscopic images of oral tattoos associated with dental alloys. A and B: Case 14. Multiple points of black pigmentation were identified on the bilateral buccal mucosa of a 68-year-old man (arrow). The pigmented lesions were adjacent to the metal crowns of the gold-silver-palladium alloys.

demarcated into clusters (Figure 13B). Histopathological examination of the endoscopic biopsy specimen confirmed a diagnosis of papilloma.

Baishideng® WJGE | https://www.wjgnet.com

Iwamuro M et al. Oral and pharyngolaryngeal benign lesions

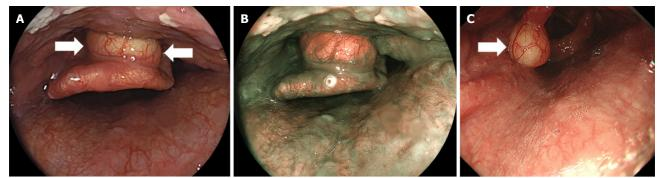

DOI: 10.4253/wjge.v15.i7.496 Copyright ©The Author(s) 2023.

Figure 12 Endoscopic images of retention cysts. A and B: Case 15. A 60-year-old man had a retention cyst on the ventral side of the epiglottis (arrows); A: White light; B: Blue laser imaging; C: Case 16. An 80-year-old woman also presented with a retention cyst on the left side of the epiglottis (arrow).

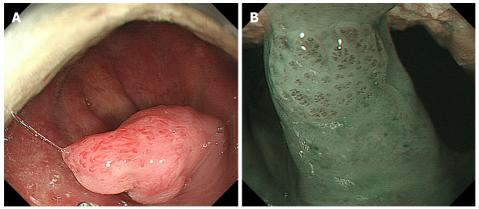

DOI: 10.4253/wjge.v15.i7.496 Copyright ©The Author(s) 2023.

Figure 13 Endoscopic images of papilloma. A and B: Case 17. A 67-year-old man had reddish wart-like projections on the uvula; A: White light; B: Magnified observation with narrow band imaging. Papilloma was diagnosed based on the pathological analysis of the biopsied specimen.

RADIATION-INDUCED CHANGES

Radiation therapy is used to treat malignant lesions in the oral cavity, pharynx, and larynx[48,49]. This therapeutic modality induces several mucosal alterations, including mucosal erythema, friability, erosion, and angiectasia. Caution is required during endoscopic observation of irradiated regions, as differentiating between neoplastic lesions (*i.e.*, recurrence of cancer) and radiation-induced mucosal alterations may be challenging.

A 58-year-old man who had undergone radiotherapy for laryngeal cancer (Case 18) showed patchy redness in the pharyngolaryngeal region (Figure 14A). Another 70-year-old man with a history of laryngeal cancer treated with radiotherapy (Case 19) showed vascular dilatation in the larynx (Figure 14B), which was observed more strongly on BLI (Figure 14C).

SKIN FLAP

In reconstructive surgery for oral and pharyngeal defects, skin flaps or skin grafts are sometimes used for both functional and cosmetic restoration. Differentiation between these techniques is defined by vascularization, as a skin graft relies on the vascular bed of the recipient site for blood supply, whereas a skin flap retains its intrinsic blood supply from the donor site[50,51].

We performed a screening esophagogastroduodenoscopy in a 68-year-old man (Case 20). The patient underwent surgery for laryngeal cancer and reconstruction with a pectoralis major myocutaneous flap. Esophagogastroduodenoscopy revealed a clearly demarcated, yellowish-white skin flap through the pharynx, larynx, and esophagus (Figure 15A and B). In a 71-year-old man who underwent reconstructive surgery for laryngeal cancer (Case 21), a pectoralis major myocutaneous flap was observed during esophagogastroduodenoscopy (Figure 15C).

Zaishidena® WJGE | https://www.wjgnet.com

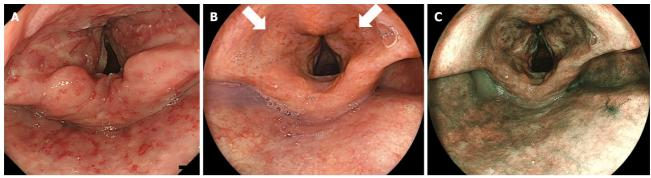

DOI: 10.4253/wjge.v15.i7.496 Copyright ©The Author(s) 2023.

Figure 14 Endoscopic images of radiation-induced changes. A: Case 18. A 58-year-old man who had undergone radiotherapy for laryngeal cancer developed patchy redness, White light; B and C: Case 19. A 70-year-old man with a history of laryngeal cancer treated with radiotherapy shows vascular dilatation of the larynx (arrows); B: Blue laser imaging.

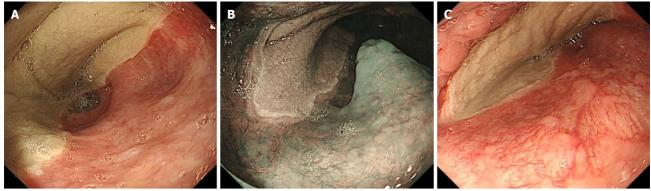

DOI: 10.4253/wjge.v15.i7.496 **Copyright** ©The Author(s) 2023.

Figure 15 Endoscopic images of skin flap. A and B: Case 20. In a 68-year-old man who underwent surgery for laryngeal cancer and reconstruction with a pectoralis major myocutaneous flap, esophagogastroduodenoscopy revealed a clearly demarcated yellowish white skin flap; A: White light; B: Narrow band imaging; C: Case 21. A pectoralis major myocutaneous flap was observed in a 71-year-old man who underwent reconstructive surgery for laryngeal cancer.

VOCAL CORD PARESIS

Paresis of the vocal cords denotes a condition in which one or both the vocal cords suffer an impairment in their motility or function [52,53]. The possible etiologies of vocal cord paresis include congenital factors, infectious agents, neoplasms, traumatic incidents, endocrine diseases (*e.g.*, thyroid disorders), and systemic neurological disorders. Hoarseness, breathiness, dysphonia, dysphagia, and/or dyspnea may occur because of vocal cord paresis.

A 65-year-old man (Case 22) underwent surgery for advanced esophageal cancer. His right recurrent laryngeal nerve was injured during surgery, resulting in unilateral vocal cord paresis. Subsequent esophagogastroduodenoscopy revealed that the right vocal cord displayed no movement during respiration (Figure 16A) and phonation (Figure 16B) owing to paresis.

VOCAL FOLD LEUKOPLAKIA

Vocal fold leukoplakia, also known as laryngeal leukoplakia, refers to the manifestation of white patches or plaques on the mucosa of the vocal cords[54,55]. Smoking or chewing tobacco is a primary risk factor for the development of vocal fold leukoplakia. In addition, this condition is commonly linked to excessive alcohol consumption, viral infections such as human papillomavirus, chronic laryngopharyngeal reflux, and voice misuse[56]. It is important to note that the term "leukoplakia" does not indicate a specific histological diagnosis, as it encompasses several histological features, including benign, premalignant, and malignant lesions[57]. Although excisional surgery is the primary modality for treating vocal fold leukoplakia, a definitive threshold for surgical intervention remains elusive owing to the need for judicious therapeutic decision-making that optimizes both vocal function and oncologic safety[58]. Consequently, referral to an otolaryngologist is a crucial step when vocal fold leukoplakia is identified during esophagogastroduodenoscopy.

Figure 17 shows vocal fold leukoplakia observed in a 68-year-old man (Case 23). A whitish nodular lesion was observed mainly on the right side of the vocal fold (Figure 17A), which was emphasized on NBI (Figure 17B). The patient had undergone a biopsy of the leukoplakia lesion at 64 years of age. A pathological diagnosis of dysplasia was made, and

Baishideng® WJGE | https://www.wjgnet.com

Iwamuro M et al. Oral and pharyngolaryngeal benign lesions

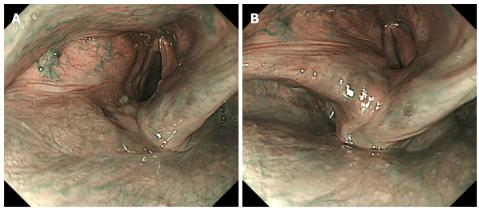

DOI: 10.4253/wjge.v15.i7.496 Copyright ©The Author(s) 2023.

Figure 16 Endoscopic images of vocal cord paresis. A and B: Case 22. Esophagogastroduodenoscopy of a 65-year-old man with right vocal cord paresis revealed that the right vocal cord displayed no movement during respiration and phonation; A: Respiration; B: Phonation.

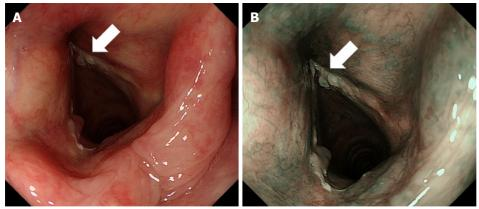

DOI: 10.4253/wjge.v15.i7.496 Copyright ©The Author(s) 2023.

Figure 17 Endoscopic images of vocal fold leukoplakia. A and B: Case 23. A 68-year-old man presented with leukoplakia of the vocal fold (arrow). A pathological diagnosis of dysplasia was made; A: White light; B: Narrow band imaging.

the vocal fold lesion was under active surveillance by otolaryngologists.

CONCLUSION

We presented representative endoscopic images of dental caries, cleft palate, palatal torus, bifid uvula, compression by cervical osteophytes, tonsil hyperplasia, black hairy tongue, oral candidiasis, oral and pharyngolaryngeal ulcers, pharyngeal melanosis, oral tattoos associated with dental alloys, epiglottic cysts, papilloma, radiation-induced changes, skin flap, vocal cord paresis, and vocal fold leukoplakia. The images show various lesions observed in the oral and pharyngolaryngeal regions during esophagogastroduodenoscopy. While it is essential to consult otolaryngologists or dentists when the diagnosis cannot be established by endoscopists, the benefits of acquiring foundational knowledge concerning oral and pharyngolaryngeal lesions and identifying them for the welfare of patients cannot be denied. We believe that this mini-review will be valuable to endoscopists seeking to enhance their understanding of oral and pharyngolaryngeal lesions.

FOOTNOTES

Author contributions: Iwamuro M designed the research study and wrote the paper; Iwamuro M, Hamada K, Kawano S, and Kawahara Y collected the data; Hamada K critically reviewed the manuscript for important intellectual content; and Otsuka M approved the manuscript.

Conflict-of-interest statement: All the authors report no relevant conflicts of interest for this article.

Open-Access: This article is an open-access article that was selected by an in-house editor and fully peer-reviewed by external reviewers.



It is distributed in accordance with the Creative Commons Attribution NonCommercial (CC BY-NC 4.0) license, which permits others to distribute, remix, adapt, build upon this work non-commercially, and license their derivative works on different terms, provided the original work is properly cited and the use is non-commercial. See: https://creativecommons.org/Licenses/by-nc/4.0/

Country/Territory of origin: Japan

ORCID number: Masaya Iwamuro 0000-0002-1757-5754; Kenta Hamada 0000-0003-0768-3783; Yoshiro Kawahara 0000-0002-0509-251X; Motoyuki Otsuka 0000-0003-2869-2881.

S-Editor: Lin C L-Editor: A P-Editor: Xu ZH

REFERENCES

- Hamada K, Ishihara R, Yamasaki Y, Akasaka T, Arao M, Iwatsubo T, Shichijo S, Matsuura N, Nakahira H, Kanesaka T, Yamamoto S, Takeuchi Y, Higashino K, Uedo N, Kawahara Y, Okada H. Transoral endoscopic examination of head and neck region. Dig Endosc 2018; 30: 516-521 [PMID: 29637617 DOI: 10.1111/den.13071]
- Okamoto N, Morimoto H, Yamamoto Y, Kanda K, Nankinzan R, Kasamatsu S, Yoshimura S, Kan M, Nakano A, Hosaka S, Watanabe Y, 2 Arahata K, Toyama Y, Okamura A, Yamaguchi T, Yano T. Skill-up study of systemic endoscopic examination technique using narrow band imaging of the head and neck region of patients with esophageal squamous cell carcinoma: Prospective multicenter study. Dig Endosc 2019; **31**: 653-661 [PMID: 31120161 DOI: 10.1111/den.13445]
- 3 Katada C, Tanabe S, Koizumi W, Higuchi K, Sasaki T, Azuma M, Katada N, Masaki T, Nakayama M, Okamoto M, Muto M. Narrow band imaging for detecting superficial squamous cell carcinoma of the head and neck in patients with esophageal squamous cell carcinoma. Endoscopy 2010; 42: 185-190 [PMID: 20195988 DOI: 10.1055/s-0029-1243963]
- Muto M, Minashi K, Yano T, Saito Y, Oda I, Nonaka S, Omori T, Sugiura H, Goda K, Kaise M, Inoue H, Ishikawa H, Ochiai A, Shimoda T, 4 Watanabe H, Tajiri H, Saito D. Early detection of superficial squamous cell carcinoma in the head and neck region and esophagus by narrow band imaging: a multicenter randomized controlled trial. J Clin Oncol 2010; 28: 1566-1572 [PMID: 20177025 DOI: 10.1200/JCO.2009.25.4680]
- 5 Huelsen A, St John AT, Pandey R, Vokes DE, McMaster JJ, Walmsley RS, Holtmann GJ. Structured oropharynx, hypopharynx and larynx assessment during routine esophagogastroduodenoscopy improves detection of pre- and early cancerous lesions: a multicenter, comparative study. Endosc Int Open 2021; 9: E154-E162 [PMID: 33532553 DOI: 10.1055/a-1311-1014]
- Nakanishi H, Doyama H, Takemura K, Yoshida N, Tsuji K, Takeda Y, Asahina Y, Kito Y, Ito R, Hayashi T, Hirano K, Goto Y, Tominaga K, 6 Inagaki S, Waseda Y, Tsuji S, Miwa K, Kaneko Y, Yamada S, Kurumaya H, Sakumoto M, Okada T. Detection of pharyngeal cancer in the overall population undergoing upper GI endoscopy by using narrow-band imaging: a single-center experience, 2009-2012. Gastrointest Endosc 2014; 79: 558-564 [PMID: 24246793 DOI: 10.1016/j.gie.2013.09.023]
- 7 Frencken JE, Sharma P, Stenhouse L, Green D, Laverty D, Dietrich T. Global epidemiology of dental caries and severe periodontitis - a comprehensive review. J Clin Periodontol 2017; 44 Suppl 18: S94-S105 [PMID: 28266116 DOI: 10.1111/jcpe.12677]
- Tanweer T, Rana NF, Saleem I, Shafique I, Alshahrani SM, Almukhlifi HA, Alotaibi AS, Alshareef SA, Menaa F. Dental Composites with 8 Magnesium Doped Zinc Oxide Nanoparticles Prevent Secondary Caries in the Alloxan-Induced Diabetic Model. Int J Mol Sci 2022; 23 [PMID: 36555575 DOI: 10.3390/ijms232415926]
- Kuze LS, Fornari F, Collares K, Della Bona A. Association between masticatory dysfunction and gastroesophageal reflux disease: A 9 population-based study in the elderly. J Oral Rehabil 2023; 50: 150-156 [PMID: 36478604 DOI: 10.1111/joor.13399]
- 10 Lechien JR, Chiesa-Estomba CM, Calvo Henriquez C, Mouawad F, Ristagno C, Barillari MR, Schindler A, Nacci A, Bouland C, Laino L, Saussez S. Laryngopharyngeal reflux, gastroesophageal reflux and dental disorders: A systematic review. PLoS One 2020; 15: e0237581 [PMID: 32797062 DOI: 10.1371/journal.pone.0237581]
- Paradowska-Stolarz A, Mikulewicz M, Duś-Ilnicka I. Current Concepts and Challenges in the Treatment of Cleft Lip and Palate Patients-A 11 Comprehensive Review. J Pers Med 2022; 12 [PMID: 36556309 DOI: 10.3390/jpm12122089]
- Frederick R, Hogan AC, Seabolt N, Stocks RMS. An Ideal Multidisciplinary Cleft Lip and Cleft Palate Care Team. Oral Dis 2022; 28: 1412-12 1417 [PMID: 35429208 DOI: 10.1111/odi.14213]
- Beaty TH, Murray JC, Marazita ML, Munger RG, Ruczinski I, Hetmanski JB, Liang KY, Wu T, Murray T, Fallin MD, Redett RA, Raymond 13 G, Schwender H, Jin SC, Cooper ME, Dunnwald M, Mansilla MA, Leslie E, Bullard S, Lidral AC, Moreno LM, Menezes R, Vieira AR, Petrin A, Wilcox AJ, Lie RT, Jabs EW, Wu-Chou YH, Chen PK, Wang H, Ye X, Huang S, Yeow V, Chong SS, Jee SH, Shi B, Christensen K, Melbye M, Doheny KF, Pugh EW, Ling H, Castilla EE, Czeizel AE, Ma L, Field LL, Brody L, Pangilinan F, Mills JL, Molloy AM, Kirke PN, Scott JM, Arcos-Burgos M, Scott AF. A genome-wide association study of cleft lip with and without cleft palate identifies risk variants near MAFB and ABCA4. Nat Genet 2010; 42: 525-529 [PMID: 20436469 DOI: 10.1038/ng.580]
- Yılmaz HN, Özbilen EÖ, Üstün T. The Prevalence of Cleft Lip and Palate Patients: A Single-Center Experience for 17 Years. Turk J Orthod 14 2019; 32: 139-144 [PMID: 31565688 DOI: 10.5152/TurkJOrthod.2019.18094]
- García-García AS, Martínez-González JM, Gómez-Font R, Soto-Rivadeneira A, Oviedo-Roldán L. Current status of the torus palatinus and 15 torus mandibularis. Med Oral Patol Oral Cir Bucal 2010; 15: e353-e360 [PMID: 19767716]
- Bezamat M, Zhou Y, Park T, Vieira AR. Genome-wide family-based study in torus palatinus affected individuals. Arch Oral Biol 2021; 130: 16 105221 [PMID: 34352448 DOI: 10.1016/j.archoralbio.2021.105221]
- 17 El Sergani AM, Anderton J, Brandebura S, Obniski M, Ginart MT, Padilla C, Butali A, Adeyemo WL, Long RE Jr, Moreno LM, Marazita ML, Weinberg SM. Prevalence of Torus Palatinus and association with dental arch shape in a multi-ethnic cohort. Homo 2020; 71: 273-280 [PMID: 33146661 DOI: 10.1127/homo/2020/1316]



- Feka P, Banon J, Leuchter I, La Scala GC. Prevalence of bifid uvula in primary school children. Int J Pediatr Otorhinolaryngol 2019; 116: 88-18 91 [PMID: 30554716 DOI: 10.1016/j.ijporl.2018.10.026]
- 19 Vilacosta I, Cañadas Godoy V. Images in clinical medicine. Bifid uvula and aortic aneurysm. N Engl J Med 2008; 359: e2 [PMID: 18614778 DOI: 10.1056/NEJMicm070582]
- Sales SAG, Santos ML, Machado RA, Dias VO, Nascimento JE, Swerts MSO, Júnior HM, Martelli DRB. Incidence of bifid uvula and its 20 relationship to submucous cleft palate and a family history of oral cleft in the Brazilian population. Braz J Otorhinolaryngol 2018; 84: 687-690 [PMID: 28886940 DOI: 10.1016/j.bjorl.2017.08.004]
- Srivastava SK, Bhosale SK, Lohiya TA, Aggarwal RA. Giant Cervical Osteophyte: An Unusual Cause of Dysphagia. J Clin Diagn Res 2016; 21 10: MD01-MD02 [PMID: 27891363 DOI: 10.7860/JCDR/2016/20172.8722]
- Mallepally AR, Tandon V, Chhabra HS. Dysphagia in a Young Adult: Rare Case of Giant Cervical Osteophyte. Asian J Neurosurg 2020; 15: 22 218-221 [PMID: 32181207 DOI: 10.4103/ajns.AJNS 181 19]
- 23 Hwang JS, Chough CK, Joo WI. Giant anterior cervical osteophyte leading to Dysphagia. Korean J Spine 2013; 10: 200-202 [PMID: 24757489 DOI: 10.14245/kjs.2013.10.3.200]
- 24 Mashat GD, Tran HH, Urgessa NA, Geethakumari P, Kampa P, Parchuri R, Bhandari R, Alnasser AR, Akram A, Kar S, Osman F, Hamid P. The Correlation Between Otitis Media With Effusion and Adenoid Hypertrophy Among Pediatric Patients: A Systematic Review. Cureus 2022; 14: e30985 [PMID: 36465218 DOI: 10.7759/cureus.30985]
- Sung MW, Lee WH, Wee JH, Lee CH, Kim E, Kim JW. Factors associated with hypertrophy of the lingual tonsils in adults with sleep-25 disordered breathing. JAMA Otolaryngol Head Neck Surg 2013; 139: 598-603 [PMID: 23787418 DOI: 10.1001/jamaoto.2013.3263]
- Ashraf A, Menon I, Gupta R, Arora V, Ahsan I, Das D. Oral findings as predictors of obstructive sleep apnea- A case-control study. J Family 26 Med Prim Care 2022; 11: 5263-5267 [PMID: 36505666 DOI: 10.4103/jfmpc.jfmpc_582_21]
- Gurvits GE, Tan A. Black hairy tongue syndrome. World J Gastroenterol 2014; 20: 10845-10850 [PMID: 25152586 DOI: 27 10.3748/wjg.v20.i31.10845]
- Jayasree P, Kaliyadan F, Ashique KT. Black Hairy Tongue. JAMA Dermatol 2022; 158: 573 [PMID: 35262655 DOI: 28 10.1001/jamadermatol.2021.5314]
- 29 Shangguan Y, Ji Z, Guo W, Hu W, Li X, Xu K. Oral Bacteria Dysbiosis in Patients with Linezolid-Induced Black Hairy Tongue: A Case Series. Infect Drug Resist 2022; 15: 5449-5454 [PMID: 36128436 DOI: 10.2147/IDR.S373266]
- Vila T, Sultan AS, Montelongo-Jauregui D, Jabra-Rizk MA. Oral Candidiasis: A Disease of Opportunity. J Fungi (Basel) 2020; 6 [PMID: 30 31963180 DOI: 10.3390/jof6010015]
- 31 Lu SY. Oral Candidosis: Pathophysiology and Best Practice for Diagnosis, Classification, and Successful Management. J Fungi (Basel) 2021; 7 [PMID: 34356934 DOI: 10.3390/jof7070555]
- Cho E, Park Y, Kim KY, Han D, Kim HS, Kwon JS, Ahn HJ. Clinical Characteristics and Relevance of Oral Candida Biofilm in Tongue 32 Smears. J Fungi (Basel) 2021; 7 [PMID: 33499213 DOI: 10.3390/jof7020077]
- Hall AH, Jacquemin D, Henny D, Mathieu L, Josset P, Meyer B. Corrosive substances ingestion: a review. Crit Rev Toxicol 2019; 49: 637-669 33 [PMID: 32009535 DOI: 10.1080/10408444.2019.1707773]
- Gelu-Simeon M, Chuong AP, Saliba F, Thiery G, Laurent M, Vilain C, Borel M, Amaral L, Alexis M, Saint-Georges G, Saillard E. 34 Submucosal hematoma: a new distinctive sign during emergency upper digestive endoscopy for ammonia ingestion. BMC Gastroenterol 2018; 18: 92 [PMID: 29925326 DOI: 10.1186/s12876-018-0809-8]
- 35 Kluger Y, Ishay OB, Sartelli M, Katz A, Ansaloni L, Gomez CA, Biffl W, Catena F, Fraga GP, Di Saverio S, Goran A, Ghnnam W, Kashuk J, Leppäniemi A, Marwah S, Moore EE, Bala M, Massalou D, Mircea C, Bonavina L. Caustic ingestion management: world society of emergency surgery preliminary survey of expert opinion. World J Emerg Surg 2015; 10: 48 [PMID: 26478740 DOI: 10.1186/s13017-015-0043-4]
- Muñoz-Corcuera M, Esparza-Gómez G, González-Moles MA, Bascones-Martínez A. Oral ulcers: clinical aspects. A tool for dermatologists. 36 Part I. Acute ulcers. Clin Exp Dermatol 2009; 34: 289-294 [PMID: 19309371 DOI: 10.1111/j.1365-2230.2009.03220.x]
- Muñoz-Corcuera M, Esparza-Gómez G, González-Moles MA, Bascones-Martínez A. Oral ulcers: clinical aspects. A tool for dermatologists. 37 Part II. Chronic ulcers. Clin Exp Dermatol 2009; 34: 456-461 [PMID: 19522982 DOI: 10.1111/j.1365-2230.2009.03219.x]
- Kawano S, Hiraoka S, Okada H, Akita M, Iwamuro M, Yamamoto K. Clinical Features of Intestinal Behçet's Disease Associated with 38 Myelodysplastic Syndrome and Trisomy 8. Acta Med Okayama 2015; 69: 365-369 [PMID: 26690248 DOI: 10.18926/AMO/53912]
- Changela K, Reddy M. Smoker's melanosis: Isolated pigmented lesion in the laryngopharynx and esophagus. Turk J Gastroenterol 2017; 28: 39 524-525 [PMID: 29086722 DOI: 10.5152/tjg.2017.17186]
- Yokoyama A, Mizukami T, Omori T, Yokoyama T, Hirota T, Matsushita S, Higuchi S, Maruyama K, Ishii H, Hibi T. Melanosis and 40 squamous cell neoplasms of the upper aerodigestive tract in Japanese alcoholic men. Cancer Sci 2006; 97: 905-911 [PMID: 16805853 DOI: 10.1111/i.1349-7006.2006.00260.x]
- Panucci BZM, Ferrisse TM, Bufalino A, León JE. Concomitant endogenous and exogenous etiology for gingival pigmentation. Dermatol 41 Online J 2021; 27 [PMID: 34755968 DOI: 10.5070/D327854720]
- Iwamuro M, Kawahara Y, Okada H. Oral Tattoos Associated with Dental Alloys. Intern Med 2020; 59: 1331-1332 [PMID: 32074579 DOI: 42 10.2169/internalmedicine.4163-19]
- Dubach P, Caversaccio M. Images in clinical medicine. Amalgam tattoo. N Engl J Med 2011; 364: e29 [PMID: 21488760 DOI: 43 10.1056/NEJMicm1011669]
- Ahmed ME, Ahmed ME, El Batawi AM, Abdelfattah HM, Jelassi N. Internal Hypopharyngeal Cyst: A Review of Literature. Dysphagia 2019; 44 **34**: 487-498 [PMID: 30927081 DOI: 10.1007/s00455-019-10003-2]
- Woodfield CA, Levine MS, Rubesin SE, Laufer I, Mirza N. Pharyngeal retention cysts: radiographic findings in seven patients. AJR Am J 45 Roentgenol 2005; 184: 793-796 [PMID: 15728599 DOI: 10.2214/ajr.184.3.01840793]
- Ding D, Yin G, Guo W, Huang Z. Analysis of lesion location and disease characteristics of pharyngeal and laryngeal papilloma in adult. Eur 46 Arch Otorhinolaryngol 2023; 280: 289-295 [PMID: 35939058 DOI: 10.1007/s00405-022-07575-5]
- 47 Hirai R, Makiyama K, Higuti Y, Ikeda A, Miura M, Hasegawa H, Kinukawa N, Ikeda M. Pharyngeal squamous cell papilloma in adult Japanese: comparison with laryngeal papilloma in clinical manifestations and HPV infection. Eur Arch Otorhinolaryngol 2012; 269: 2271-2276 [PMID: 22215212 DOI: 10.1007/s00405-011-1908-0]
- Sroussi HY, Epstein JB, Bensadoun RJ, Saunders DP, Lalla RV, Migliorati CA, Heaivilin N, Zumsteg ZS. Common oral complications of 48 head and neck cancer radiation therapy: mucositis, infections, saliva change, fibrosis, sensory dysfunctions, dental caries, periodontal disease,



and osteoradionecrosis. Cancer Med 2017; 6: 2918-2931 [PMID: 29071801 DOI: 10.1002/cam4.1221]

- Caudell JJ, Gillison ML, Maghami E, Spencer S, Pfister DG, Adkins D, Birkeland AC, Brizel DM, Busse PM, Cmelak AJ, Colevas AD, 49 Eisele DW, Galloway T, Geiger JL, Haddad RI, Hicks WL, Hitchcock YJ, Jimeno A, Leizman D, Mell LK, Mittal BB, Pinto HA, Rocco JW, Rodriguez CP, Savvides PS, Schwartz D, Shah JP, Sher D, St John M, Weber RS, Weinstein G, Worden F, Yang Bruce J, Yom SS, Zhen W, Burns JL, Darlow SD. NCCN Guidelines® Insights: Head and Neck Cancers, Version 1.2022. J Natl Compr Canc Netw 2022; 20: 224-234 [PMID: 35276673 DOI: 10.6004/jnccn.2022.0016]
- de Bree R, Rinaldo A, Genden EM, Suárez C, Rodrigo JP, Fagan JJ, Kowalski LP, Ferlito A, Leemans CR. Modern reconstruction techniques 50 for oral and pharyngeal defects after tumor resection. Eur Arch Otorhinolaryngol 2008; 265: 1-9 [PMID: 17684754 DOI: 10.1007/s00405-007-0413-y]
- 51 Zhang S, Wu S, Liu L, Zhu D, Zhu Q, Li W. Assessment of Quality of Life of Free Anterolateral Thigh Flap for Reconstruction of Tissue Defects of Total or Near-Total Glossectomy. J Oncol 2020; 2020: 2920418 [PMID: 33101411 DOI: 10.1155/2020/2920418]
- 52 Liao LJ, Wang CT. Management of Unilateral Vocal Fold Paralysis after Thyroid Surgery with Injection Laryngoplasty: State of Art Review. Front Surg 2022; 9: 876228 [PMID: 35465431 DOI: 10.3389/fsurg.2022.876228]
- Ha JF. Unilateral vocal fold palsy & dysphagia: A review. Auris Nasus Larynx 2020; 47: 315-334 [PMID: 32273191 DOI: 53 10.1016/j.anl.2020.03.001]
- Hamdan AL, Ghanem A, Natout TE, Khalifee E. Diagnostic Yield of Office-Based Laryngeal Biopsy in Patients With Leukoplakia; A Case 54 Study With Review of the Literature. J Voice 2023; 37: 282-286 [PMID: 33516647 DOI: 10.1016/j.jvoice.2020.11.026]
- Botini DS, Rodrigues SA, Castilho GL, Mercuri G, Martins RHG. Vocal Folds Leukoplakia: The Efficacy of Vitamin A in the Initial 55 Treatment. Int Arch Otorhinolaryngol 2023; 27: e97-e103 [PMID: 36714893 DOI: 10.1055/s-0042-1742767]
- Campo F, Ralli M, Di Stadio A, Greco A, Pellini R, de Vincentiis M. Role of Narrow Band Imaging Endoscopy in Preoperative Evaluation of 56 Laryngeal Leukoplakia: A Review of the Literature. Ear Nose Throat J 2022; 101: NP403-NP408 [PMID: 33213196 DOI: 10.1177/0145561320973770]
- Burkhardt A. Morphological assessment of malignant potential of epithelial hyperplastic lesions. Acta Otolaryngol Suppl 1997; 527: 12-16 57 [PMID: 9197473 DOI: 10.3109/00016489709124026]
- Klimza H, Pietruszewska W, Rosiak O, Morawska J, Nogal P, Wierzbicka M. Leukoplakia: An Invasive Cancer Hidden within the Vocal 58 Folds. A Multivariate Analysis of Risk Factors. Front Oncol 2021; 11: 772255 [PMID: 34966677 DOI: 10.3389/fonc.2021.772255]





Published by Baishideng Publishing Group Inc 7041 Koll Center Parkway, Suite 160, Pleasanton, CA 94566, USA Telephone: +1-925-3991568 E-mail: bpgoffice@wjgnet.com Help Desk: https://www.f6publishing.com/helpdesk https://www.wjgnet.com

