

Case Report

## A Case of Vascular Graft Infection Caused by *Staphylococcus lugdunensis* after Femoropopliteal Bypass Operation

Hideharu Hagiya<sup>a,b\*</sup>, Mitsuaki Matsumoto<sup>c</sup>, Takahiko Yamasawa<sup>c</sup>,  
Yuto Haruki<sup>d</sup>, and Fumio Otsuka<sup>a</sup>

<sup>a</sup>Department of General Medicine, Okayama University Graduate School of Medicine, Dentistry and Pharmaceutical Sciences, Okayama 700-8558, Japan, <sup>b</sup>Emergency Unit and Critical Care Center, Departments of <sup>c</sup>Cardiac Surgery, and <sup>d</sup>Pharmacy, Tsuyama Central Hospital, Tsuyama, Okayama 708-0841, Japan

A 79-year-old man who had undergone a right femoropopliteal (FP) bypass operation 6 weeks previously was diagnosed with vascular graft infection caused by *Staphylococcus lugdunensis*. Another FP bypass operation was performed, with long-term administration of antibiotics, and the patient eventually recovered well without any recurrences for over 2 years. Although *S. lugdunensis* is classified as coagulase-negative *Staphylococcus*, its pathogenicity has been reported to be equal to that of *S. aureus*. Based on the literature review, the organism characteristically colonizes the inguinal area of human skin; thus, operations such as FP bypass grafting may place patients at a relatively high risk for infection by *S. lugdunensis*, a potentially high-pathogenicity organism.

**Key words:** coagulase-negative *Staphylococcus* (CNS), femoropopliteal (FP) bypass, *Staphylococcus lugdunensis*, vacuum-assisted closure (VAC) therapy, vascular graft infection (VGI)

Generally, coagulase-negative *Staphylococcus* (CNS) is considered relatively less pathogenic than *Staphylococcus aureus*. In fact, CNS rarely causes severe diseases in clinical situations. However, *Staphylococcus lugdunensis*, though microbiologically classified into CNS, has high pathogenicity, comparable to that of *S. aureus*, with a poor prognosis [1]. To date, various kinds of *S. lugdunensis* infection cases such as infective endocarditis (IE), skin and soft tissue infection, and bone and joint infection have been reported. As with other CNS organisms, it often manifests in conjunction with prosthetic devices; infections related to artificial joints, ventriculo-peritoneal shunts, heart valves, and pacemakers have been also described [2]. Recently, Choi *et al.* reported

that approximately 60% of nosocomial *S. lugdunensis* bacteremia cases were caused by central line infection [3]. However, there has been no well-documented report concerning vascular graft infection (VGI) so far. Here, we report a case of *S. lugdunensis* VGI after a femoropopliteal (FP) bypass grafting operation.

### Case Report

A 79-year-old man (Height: 167 cm, Body weight: 60 kg) with a history of hypertension (for 9 years), arteriosclerosis obliterans (ASO), and vascular graft bypass of the left lower extremity (9 years previously), presented at our hospital with 2 days' history of right leg lassitude and coldness. The ankle brachial index (ABI) was 0.29 on right side and 0.99 on left side. He was diagnosed with ASO of the right femoral artery (Fontaine class 2) and received a right FP bypass operation using a Gore-Tex graft. In the nor-

mal clinical course after surgery, clinical symptoms and ABI showed improvement, and he was discharged without any complications.

Approximately 6 weeks later, the patient returned to the hospital complaining of mild fever and right femoral pain. Upon examination, a surgeon observed exudate leaking from the surgical wound, although the concurrent laboratory examination had not detected elevation of inflammatory markers. Irrigation and oral antibiotic (cefcapene pivoxil) was initiated; however, high fever emerged and the patient was readmitted 60 days after the initial operation.

His vital signs on readmission were as follows: blood pressure, 130/68 mmHg; heart rate, 96 beats per minute; body temperature, 39.0°C. Physical examination revealed redness and tenderness of the inner aspect of his right thigh. The patient did not exhibit any symptoms relating to IE such as cardiac murmur or embolization of peripheral vessels. His transthoracic echocardiogram was negative for vegetation on valves. Laboratory testing revealed an elevated inflammatory status (white blood cell count, 9,900/mm<sup>3</sup>; and C-reactive protein level, 10.2 mg/dL), but no other specific results. The infected graft was completely removed, and another right FP bypass operation was performed, again with synthetic Gore-Tex graft. This time the bypass was routed via the lateral side of the infected femoral region to avoid re-infection. The surgical wound was left open and vacuum-assisted closure (VAC) therapy was initiated. Gram staining of the abscess pooled around the infected graft revealed inflammatory cells and Gram-positive cluster-forming cocci, and linezolid (600 mg every 12 h) was initiated intravenously.

Later, *S. lugdunensis* was detected from two sets of blood cultures, the abscess obtained from the surgical site, and a thrombus inside the graft (Microscan Walkaway, SIEMENS, CA, USA). According to the result of antibiotics susceptibility testing (Table 1), the antibiotic was changed to vancomycin 2 weeks after the operation, and a total of 8 weeks of intravenous antibiotic therapy was successfully given. VAC therapy was regularly performed every 3 to 4 days and continued for approximately 8 weeks. Complete healing of the local wound was finally achieved and the patient was discharged without any subsequent infectious complications over 2 years.

**Table 1** Antibiotic susceptibility testing of *S. lugdunensis*

Antibiotics	MIC ( $\mu\text{g/mL}$ )
Penicillin G	>8
Ampicillin	>8
Cefazolin	$\leq 8$
Cefotiam	$\leq 8$
Flomoxef	$\leq 4$
Imipenem	$\leq 1$
Gentamicin	>8
Arbekacin	2
Minocycline	$\leq 2$
Clindamycin	$\leq 0.5$
Levofloxacin	$\leq 0.5$
Fosfomycin	>16
Sulfamethoxazole/Trimethoprim	$\leq 1$
Vancomycin	2
Teicoplanin	$\leq 2$
Linezolid	$\leq 2$

MIC, minimum inhibitory concentration.

## Discussion

*S. lugdunensis* was first detected in 1988 and differentiated from the closely related but more virulent *S. aureus* by its inability to produce free coagulase [4]. Among over 40 recognized species of CNS, this organism is unique in 2 major points.

First is its similarity to *S. aureus* with respect to pathogenicity and biochemical properties: *S. lugdunensis* has the potential to cause infections as severe as those attributable to *S. aureus*. In fact, a recent guideline suggests that *S. lugdunensis* bacteremia should be managed the same way as *S. aureus* bacteremia [5]. In contrast to other CNS organisms, *S. lugdunensis* is known to possess the same virulence factors as *S. aureus*, such as delta toxin-like hemolytic peptide, vitronectin (DNase and lipase), esterases, lysosome resistance, biofilm formation, and others [1]. The biochemical properties of *S. lugdunensis* also resemble those of *S. aureus*. The organism can be easily mistaken for *S. aureus* if identification is based only on the latex agglutination test. *S. lugdunensis* can be differentiated from *S. aureus* by ornithine decarboxylase detection, generation of acid from D-mannitol, and the pyrrolidonyl aminopeptidase test (Table 2).

The second distinctive characteristic of *S. lugdunensis* is its antibiotic susceptibility. According to the Clinical and Laboratory Standards Institute, its resistance to oxacillin is the same as that of *S. aureus*.

While other CNS organisms are generally resistant to oxacillin, *S. lugdunensis* is generally susceptible to most anti-staphylococcal antibiotics, including penicillin. Beta-lactamase production is found in only approximately 25% of strains, and methicillin resistance is uncommon [6]. The pathogen in the present case was a methicillin-sensitive strain.

To date, a variety of *S. lugdunensis* infections have been reported. Frank *et al.* summarized clinical cases

**Table 2** Biochemical characteristics of *S. aureus* and *S. lugdunensis*

	<i>S. aureus</i>	<i>S. lugdunensis</i>
Oxidase	(-)	(-)
Ornithine decarboxylase	(-)	(+)
Sucrose	(+)	(+)
Maltose	(+)	(+)
D-mannitol	(+)	(-)
D-mannose	(+)	(+)
D-trehalose	(+)	(+)
D-ribose	(+)	(-)
Agglutination test	(+)	(-)
Clumping test	(+)	(+)
Thermostable nucleases	(+)	(-)
pyrrolidonyl aminopeptidase test	(-)	(+)

caused by *S. lugdunensis* in their review article in 2008 [7], and concluded that IE, mainly involving native valves, is a major clinical manifestation. According to Liu *et al.*, who conducted a retrospective literature review and summarized 67 cases of *S. lugdunensis* IE between 1988 and 2008 [8], more than 80% occurred as left-sided valvular IE, 66.7% required valve replacement operations, and the mortality was 38.8%. We further investigated recent *S. lugdunensis* infection cases by performing an English-language search of PubMed from 2008 to September 2013, using the keyword phrase "*Staphylococcus lugdunensis*". On the basis of 243 cases from 49 articles, it was revealed that skin and soft tissue infection, followed by IE, is the most common manifestation of *S. lugdunensis*, as shown in Fig. 1 [1, 9-14].

As with other CNS organisms, *S. lugdunensis* is a normal flora of the human skin and has high potential to become involved with indwelling medical devices [2]. Importantly, *S. lugdunensis* characteristically resides at the perineum and inguinal area [15-19]. Vascular grafts originating in the groin area as in the present case generally have the highest rates of infection among the various types of vascular grafts. Therefore, we assume that FP bypass places patients



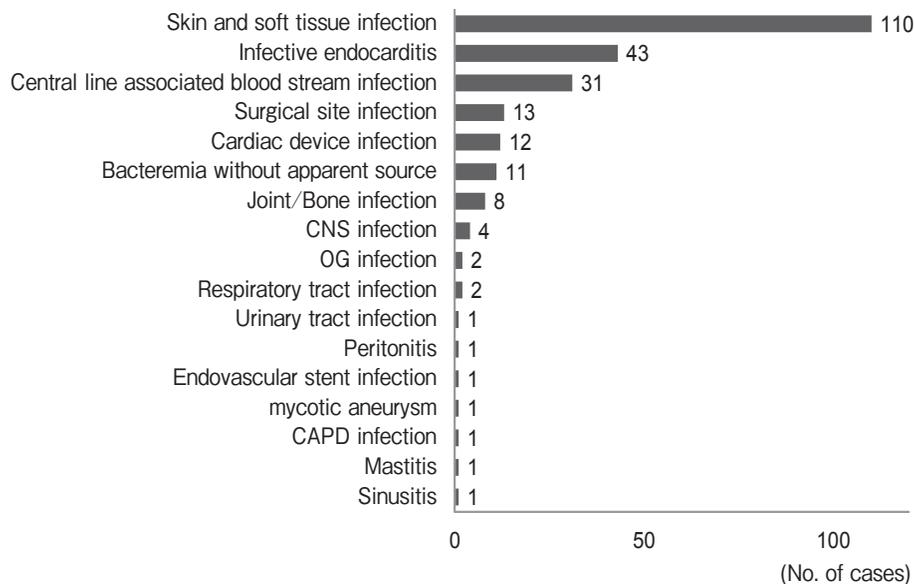

**Fig. 1** A summary of previously reported cases of *Staphylococcus lugdunensis* infection. The summary is composed of 243 cases derived from 49 publications including case reports, case series, and reviews concerning *Staphylococcus lugdunensis* infection that were reported from 2008 through September 2013. The designation "skin and soft tissue infection" includes cellulitis, necrotizing fasciitis, subcutaneous abscess, and iliopsoas abscess. CNS, central nervous system; OG, obstetrics and gynecology; and CAPD, continuous ambulatory peritoneal dialysis.

at a relatively high risk for *S. lugdunensis* infection. Although *S. lugdunensis* infections of indwelling medical devices have been reported [2], a literature review found no previous case involving VGI. The infections caused by this organism are known to have the potential to cause severe infection as discussed above. Thus, we consider that VGI caused by *S. lugdunensis* should be separated from other etiologies.

In general, antimicrobial therapy alone without surgery is associated with a high mortality [20]. Graft excision and revascularization through a non-infected site are essential for treatment of VGI. Revascularization can be accomplished by extra-anatomic bypass or partial graft excision and *in situ* reconstruction with arterial allografts, autologous veins, or antibiotic- or silver-bonded prosthetic grafts [21]. Among these, the incidence of infection in arterial allografts or autologous veins is lower than in prosthetic vascular grafts [22]. The efficacy of rifampicin-bonded grafts in preventing graft infection has been reported by 3 randomized controlled trials [23–25]. In our case, revascularization was performed using a non-antibiotic-bonded prosthetic vascular graft. However, considering the risk of reinfection, the previously proven method could be an option.

Since the patient's skin, particularly at the inguinal area, is a major source of *S. lugdunensis*, improving preoperative skin management is important for prevention. Preoperative bathing with a detergent alone can be of use [26]. The effect of daily bathing with chlorhexidine on the acquisition of methicillin-resistant *Staphylococcus aureus* has been reported in ICU patients [27, 28], and such a method can be applied for the prevention of *S. lugdunensis* infection. In addition, 2% chlorhexidine-based preparations are reported to be superior to 10% povidone-iodine in preventing surgical site infection [29], although 0.5 to 1% chlorhexidine solution is commonly used in Japan. Skin preparation using such an appropriate antiseptic agent is evaluated as critical to prevention in guidelines [30–32]. In the inguinal area, hair removal can be of concern. Removing hair using a razor is no longer recommended [32]; if needed, a hair clipper should be used so as not to damage the skin tissue. It is considered that scars made by the procedure of removing hair are vulnerable to surgical site infection. Compliance with all these fundamental principles can lead to more effective infection prophylaxis. On the

other hand, the selection of prophylactic antibiotic might be less important since *S. lugdunensis* is generally sensitive to various kinds of antibiotics.

In summary, this is the first well-documented case report of VGI caused by *S. lugdunensis*. FP bypass operation can place patients at a relatively high risk for *S. lugdunensis* infection since the organism characteristically resides at the inguinal area and the operation embeds prosthetic devices. We need to pay more attention to the clinical characteristics of cardiovascular infections caused by this potentially fatal organism, *S. lugdunensis*.

## References

1. Zinkernagel AS, Zinkernagel MS, Elzi MV, Genoni M, Gubler J, Zbinden R and Mueller NJ: Significance of *Staphylococcus lugdunensis* bacteremia: report of 28 cases and review of the literature. *Infection* (2008) 36: 314–321.
2. Shah NB, Osmon DR, Fadel H, Patel R, Kohner PC, Steckelberg JM, Mabry T and Berbari EF: Laboratory and clinical characteristics of *Staphylococcus lugdunensis* prosthetic joint infections. *J Clin Microbiol* (2010) 48: 1600–1603.
3. Choi SH, Chung JW, Lee EJ, Kim TH, Lee MS, Kang JM, Song EH, Jun JB, Kim MN, Kim YS and Woo JH: Incidence, characteristics, and outcomes of *Staphylococcus lugdunensis* bacteremia. *J Clin Microbiol* (2010) 48: 3346–3349.
4. Rogers KL, Fey PD and Rupp ME: Coagulase-negative staphylococcal infections. *Infect Dis Clin North Am* (2009) 23: 73–98.
5. Mermel LA, Allon M, Bouza E, Craven DE, Flynn P, O'Grady NP, Raad, II, Rijnders BJ, Sherertz RJ and Warren DK: Clinical practice guidelines for the diagnosis and management of intravascular catheter-related infection: 2009 Update by the Infectious Diseases Society of America. *Clin Infect Dis* (2009) 49: 1–45.
6. Herchline TE and Ayers LW: Occurrence of *Staphylococcus lugdunensis* in consecutive clinical cultures and relationship of isolation to infection. *J Clin Microbiol* (1991) 29: 419–421.
7. Frank KL, Del Pozo JL and Patel R: From clinical microbiology to infection pathogenesis: how daring to be different works for *Staphylococcus lugdunensis*. *Clin Microbiol Rev* (2008) 21: 111–133.
8. Liu PY, Huang YF, Tang CW, Chen YY, Hsieh KS, Ger LP, Chen YS and Liu YC: *Staphylococcus lugdunensis* infective endocarditis: a literature review and analysis of risk factors. *J Microbiol Immunol Infect* (2010) 43: 478–484.
9. Papapetropoulos N, Papapetropoulou M and Vantarakis A: Abscesses and wound infections due to *Staphylococcus lugdunensis*: report of 16 cases. *Infection* (2013) 41: 525–528.
10. Liang M, Mansell C, Wade C, Fisher R and Devlin G: Unusually virulent coagulase-negative *Staphylococcus lugdunensis* is frequently associated with infective endocarditis: a Waikato series of patients. *N Z Med J* (2012) 125: 51–59.
11. Tsao YT, Wang WJ, Lee SW, Hsu JC, Ho FM and Chen WL: Characterization of *Staphylococcus lugdunensis* endocarditis in patients with cardiac implantable electronic devices. *Int J Infect Dis* (2012) 16: e464–467.
12. Fadel HJ, Patel R, Vetter EA and Baddour LM: Clinical signifi-

- cance of a single *Staphylococcus lugdunensis*-positive blood culture. *J Clin Microbiol* (2011) 49: 1697–1699.
13. Klotchko A, Wallace MR, Licitra C and Sieger B: *Staphylococcus lugdunensis*: an emerging pathogen. *South Med J* (2011) 104: 509–514.
  14. Kleiner E, Monk AB, Archer GL and Forbes BA: Clinical significance of *Staphylococcus lugdunensis* isolated from routine cultures. *Clin Infect Dis* (2010) 51: 801–803.
  15. van der Mee-Marquet N, Achard A, Mereghetti L, Danton A, Minier M and Quentin R: *Staphylococcus lugdunensis* infections: high frequency of inguinal area carriage. *J Clin Microbiol* (2003) 41: 1404–1409.
  16. Matthews PC, Lazarus R, Protheroe A, Milford C and Bowler IC: Acute necrotizing sinusitis caused by *Staphylococcus lugdunensis*. *J Clin Microbiol* (2011) 49: 2740–2742.
  17. Matthews PC, Missouriis CG, Jordaan J and Lessing MP: *Staphylococcus lugdunensis* endocarditis following cardiac catheterisation. *Int J Cardiol* (2008) 130: 87–88.
  18. Takahashi N, Shimada T, Ishibashi Y, Yoshitomi H, Sugamori T, Sakane T, Sato H, Oyake N and Murakami Y: The pitfall of coagulase-negative staphylococci: a case of *Staphylococcus lugdunensis* endocarditis. *Int J Cardiol* (2009) 137: e15–17.
  19. Cevasco M and Haime M: Aortic valve endocarditis from *Staphylococcus lugdunensis*. *J Card Surg* (2012) 27: 299–300.
  20. Saleem BR, Meerwaldt R, Tielliu IF, Verhoeven EL, van den Dungen JJ and Zeebregts CJ: Conservative treatment of vascular prosthetic graft infection is associated with high mortality. *Am J Surg* (2010) 200: 47–52.
  21. Hasse B, Husmann L, Zinkernagel A, Weber R, Lachat M and Mayer D: Vascular graft infections. *Swiss Med Wkly* (2013) 143: w13754.
  22. Nagpal A and Sohail MR: Prosthetic vascular graft infections: a contemporary approach to diagnosis and management. *Curr Infect Dis Rep* (2011) 13: 317–323.
  23. D'Addato M, Curti T and Freyrie A: Prophylaxis of graft infection with rifampicin-bonded Gelseal graft: 2-year follow-up of a prospective clinical trial. Italian Investigators Group. *Cardiovasc Surg* (1996) 4: 200–204.
  24. Braithwaite BD, Davies B, Heather BP and Earnshaw JJ: Early results of a randomized trial of rifampicin-bonded Dacron grafts for extra-anatomic vascular reconstruction. *Joint Vascular Research Group. Br J Surg* (1998) 85: 1378–1381.
  25. Earnshaw JJ, Whitman B and Heather BP: Two-year results of a randomized controlled trial of rifampicin-bonded extra-anatomic dacron grafts. *Br J Surg* (2000) 87: 758–759.
  26. Rotter ML, Larsen SO, Cooke EM, Dankert J, Daschner F, Greco D, Gronross P, Jepsen OB, Lystad A and Nystrom B: A comparison of the effects of preoperative whole-body bathing with detergent alone and with detergent containing chlorhexidine gluconate on the frequency of wound infections after clean surgery. The European Working Party on Control of Hospital Infections. *J Hosp Infect* (1988) 11: 310–320.
  27. Climo MW, Sepkowitz KA, Zuccotti G, Fraser VJ, Warren DK, Perl TM, Speck K, Jernigan JA, Robles JR and Wong ES: The effect of daily bathing with chlorhexidine on the acquisition of methicillin-resistant *Staphylococcus aureus*, vancomycin-resistant Enterococcus, and healthcare-associated bloodstream infections: results of a quasi-experimental multicenter trial. *Crit Care Med* (2009) 37: 1858–1865.
  28. Climo MW, Yokoe DS, Warren DK, Perl TM, Bolon M, Herwaldt LA, Weinstein RA, Sepkowitz KA, Jernigan JA, Sanogo K and Wong ES: Effect of daily chlorhexidine bathing on hospital-acquired infection. *N Engl J Med* (2013) 368: 533–542.
  29. Darouiche RO, Wall MJ, Jr., Itani KM, Otterson MF, Webb AL, Carrick MM, Miller HJ, Awad SS, Crosby CT, Mosier MC, Alsharif A and Berger DH: Chlorhexidine-Alcohol versus Povidone-Iodine for Surgical-Site Antisepsis. *N Engl J Med* (2010) 362: 18–26.
  30. Mangram AJ, Horan TC, Pearson ML, Silver LC and Jarvis WR: Guideline for prevention of surgical site infection, 1999. Hospital Infection Control Practices Advisory Committee. *Infect Control Hosp Epidemiol* (1999) 20: 250–278; quiz 279–280.
  31. Anderson DJ, Kaye KS, Classen D, Arias KM, Podgorny K, Burstin H, Calfee DP, Coffin SE, Dubberke ER, Fraser V, Gerding DN, Griffin FA, Gross P, Klompas M, Lo E, Marschall J, Mermel LA, Nicolle L, Pegues DA, Perl TM, Saint S, Salgado CD, Weinstein RA, Wise R and Yokoe DS: Strategies to prevent surgical site infections in acute care hospitals. *Infect Control Hosp Epidemiol* (2008) 29 Suppl 1: S51–61.
  32. Bratzler DW, Dellinger EP, Olsen KM, Perl TM, Auwaerter PG, Bolon MK, Fish DN, Napolitano LM, Sawyer RG, Slain D, Steinberg JP and Weinstein RA: Clinical practice guidelines for antimicrobial prophylaxis in surgery. *Surg Infect (Larchmt)* (2013) 14: 73–156.